



J GIRON – P FAJADET

F, 55 ans

Petite AEG

DECOUVERTE FORTUITE

RT et Radios os



D
DEBOUT

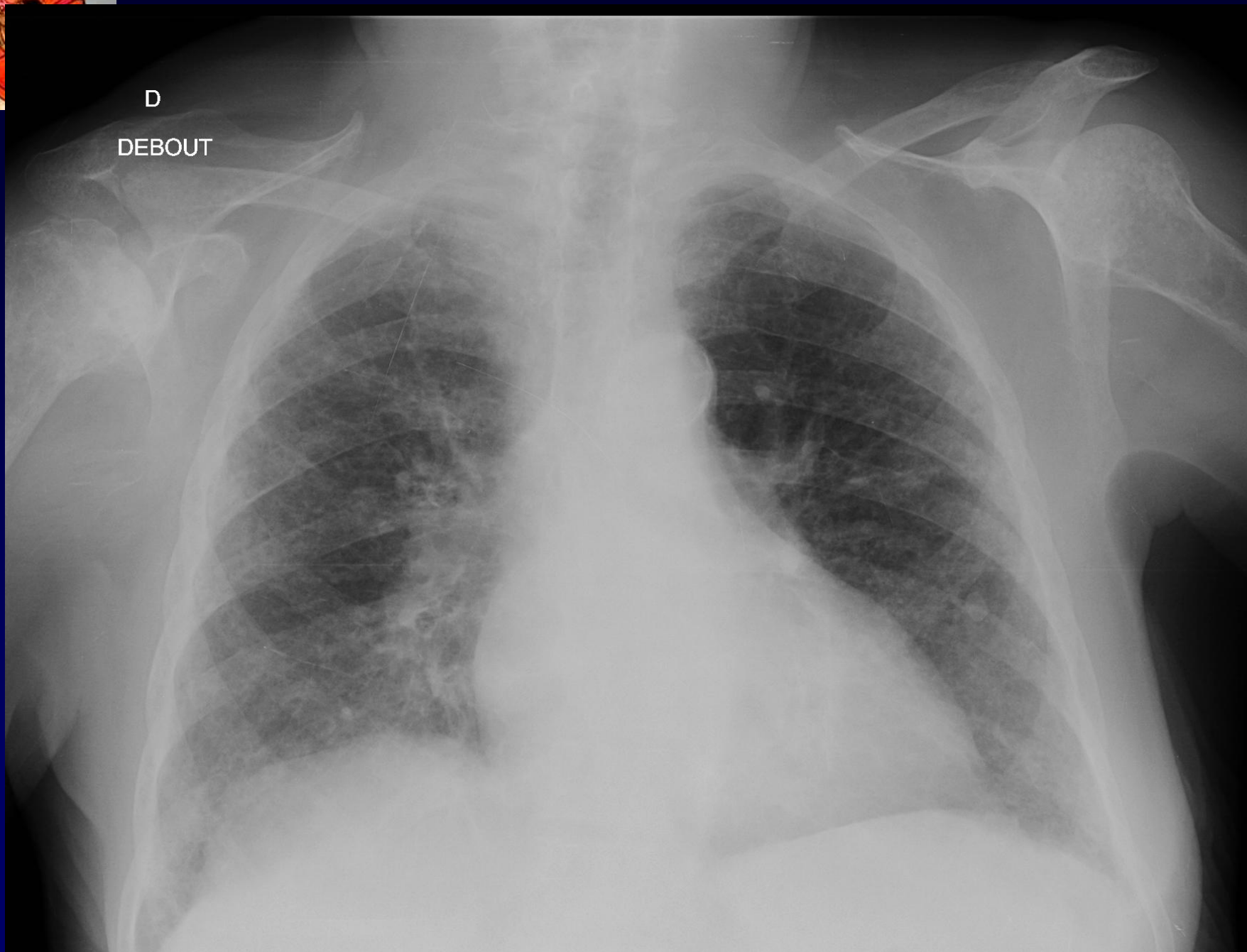

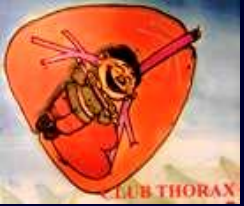

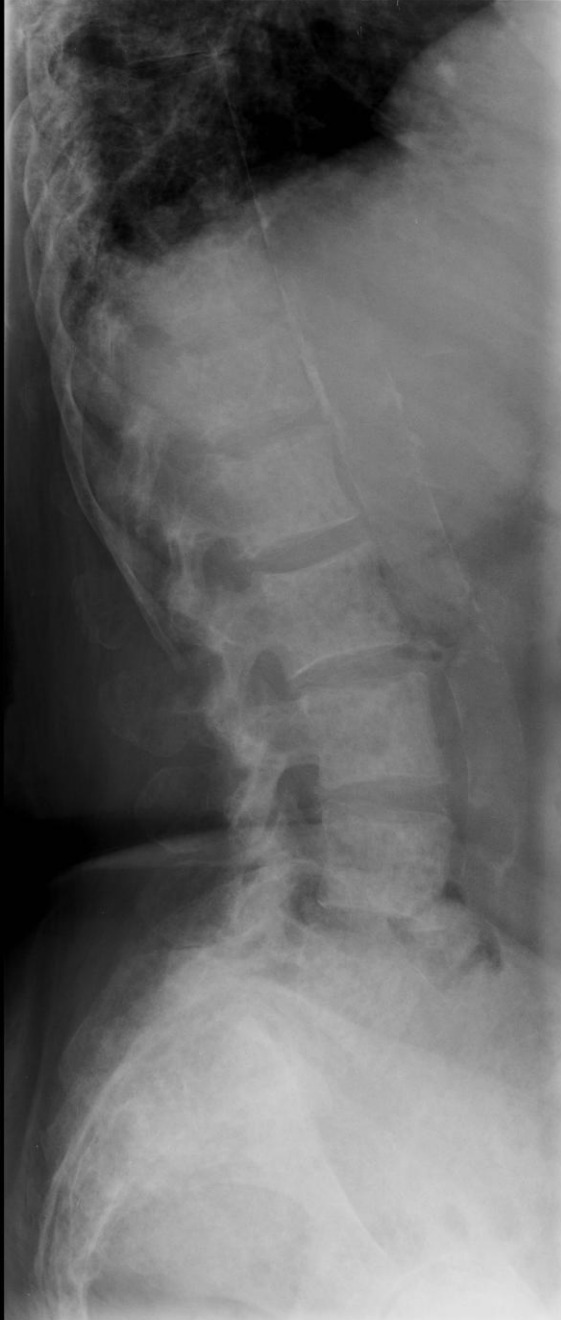

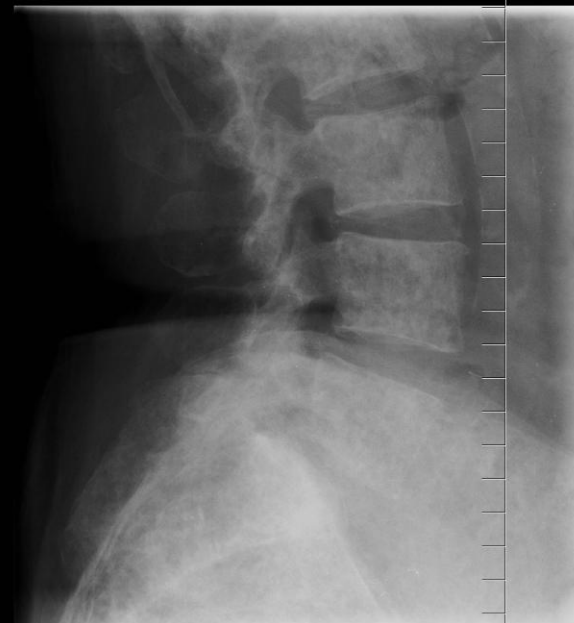

COUCHE

250 mm













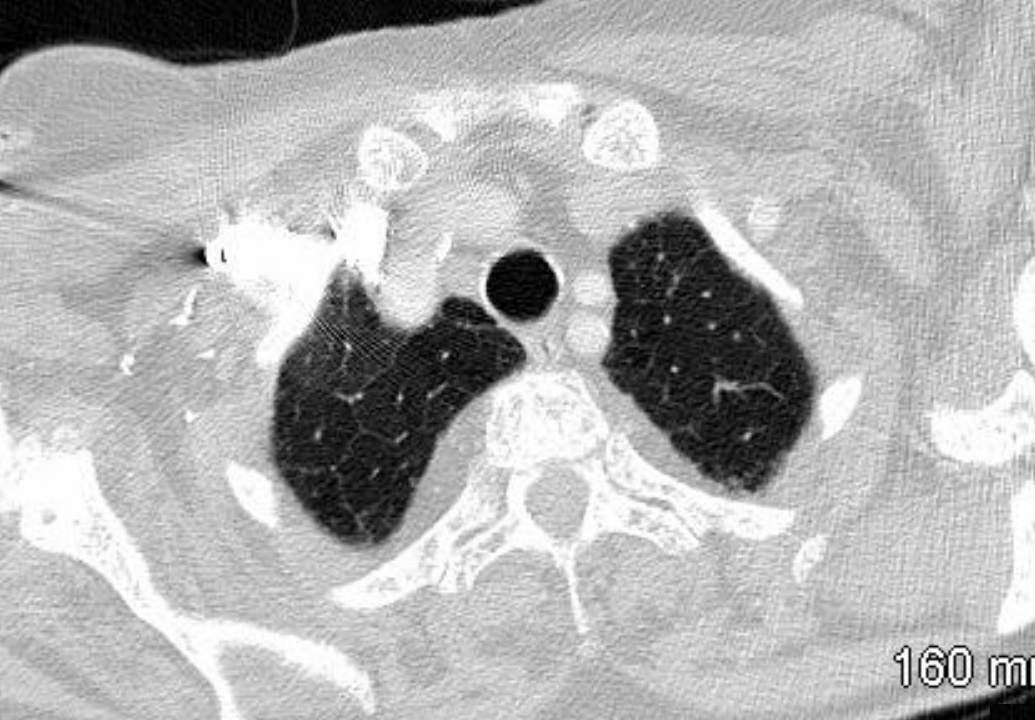

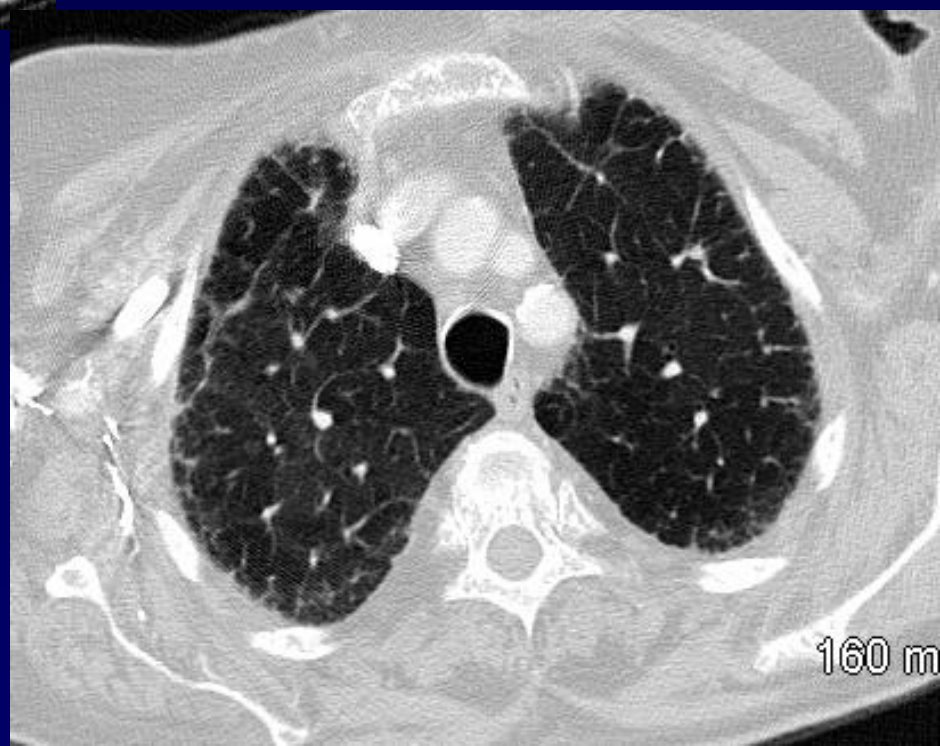

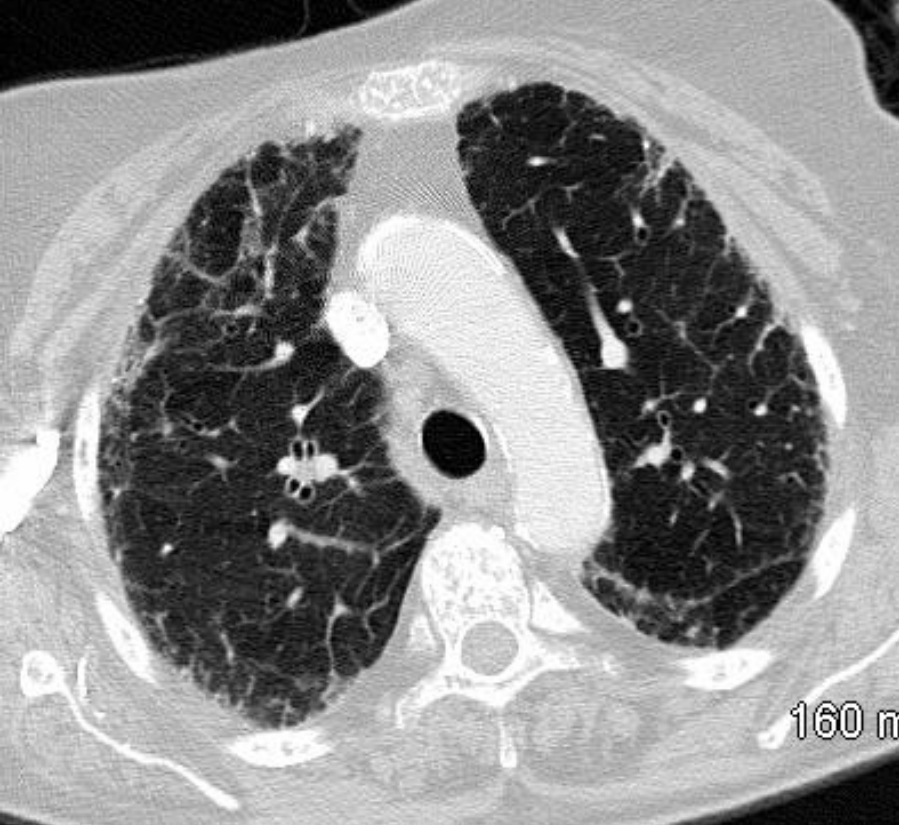

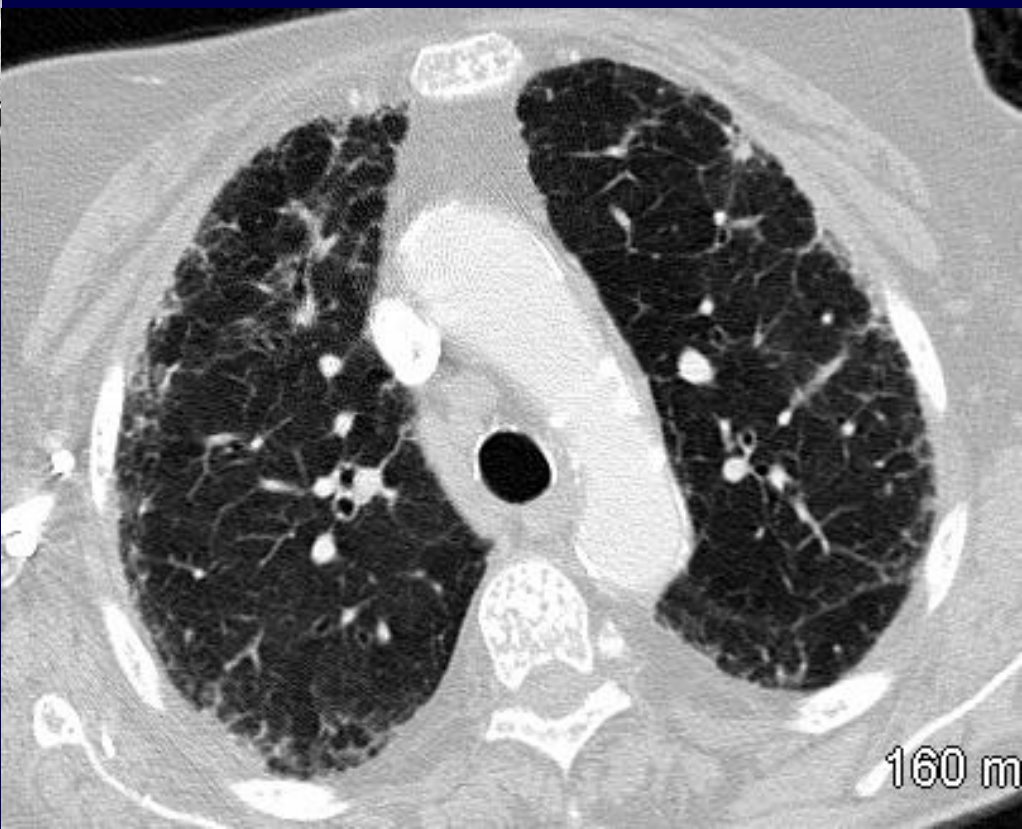

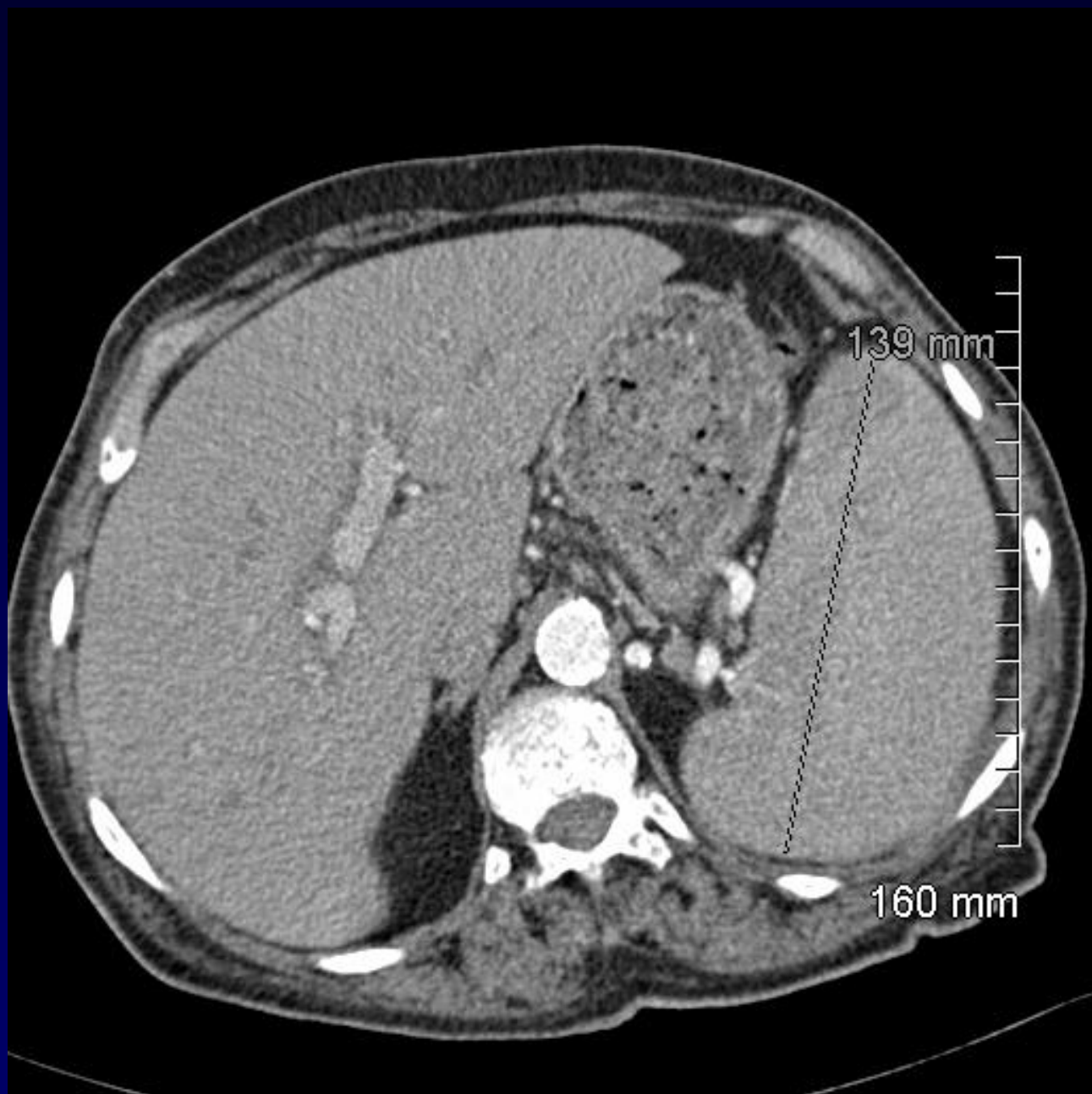

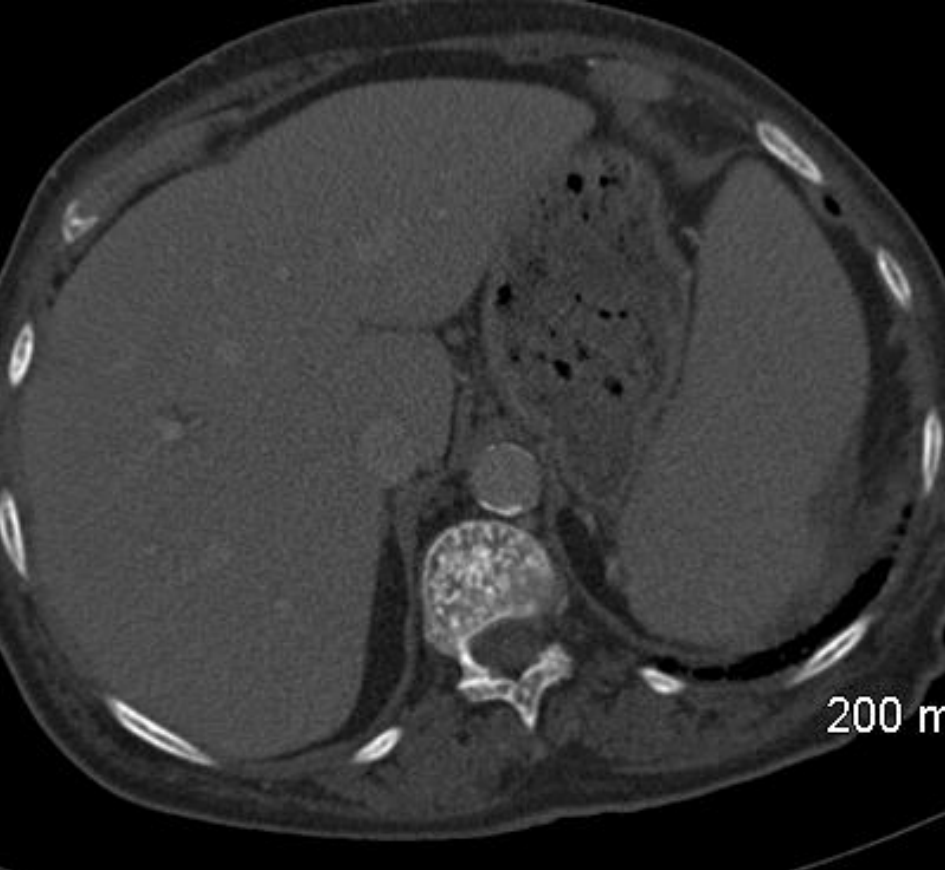

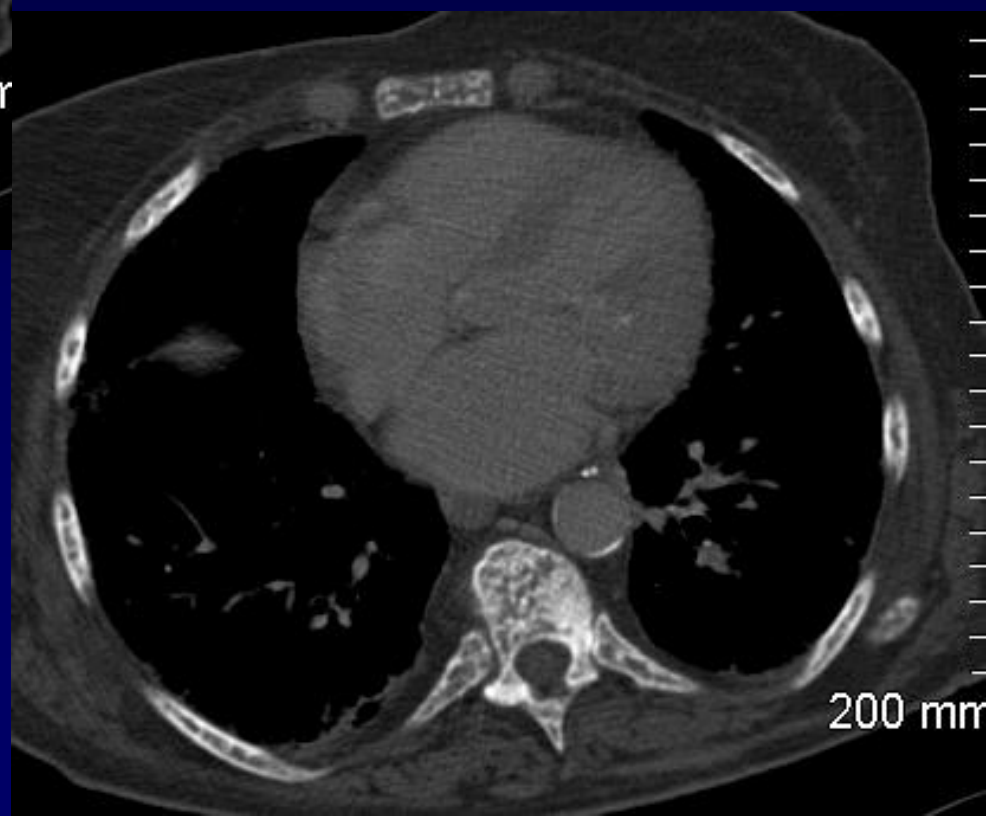

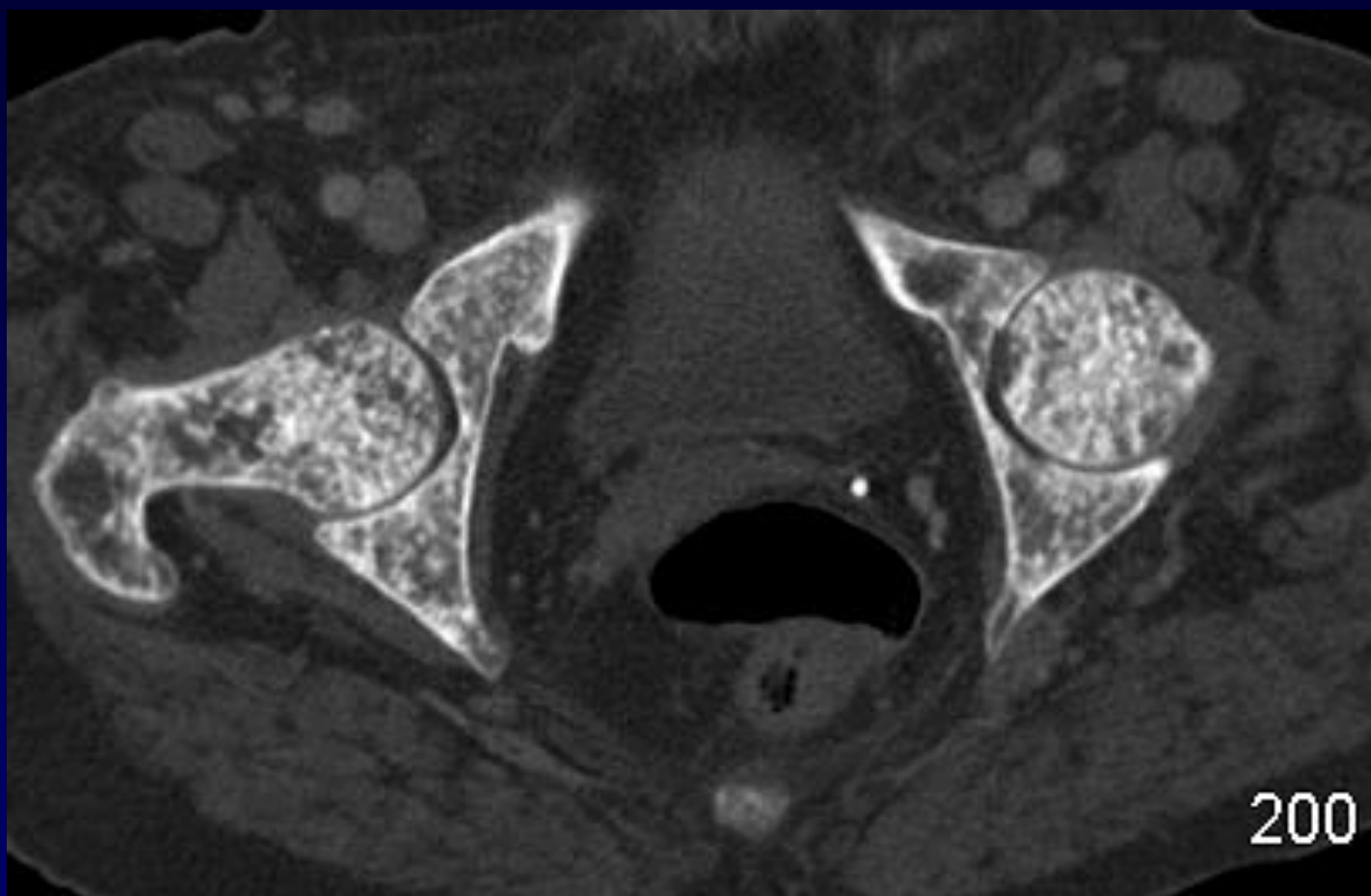

DIAGNOSTIC ?



Diagnostic

MASTOCYTOSE

Hépatosplénomégalie

Septas et PID

Et.....

OSTEOPOROCILIE diffuse